



Femme, 61 ans

Hospitalisation en neurologie pour bilan d'un accident vasculaire cérébral ischémique.

Elle est suivie pour une insuffisance rénale chronique.

Radiographie thoracique

DT COUCHEE





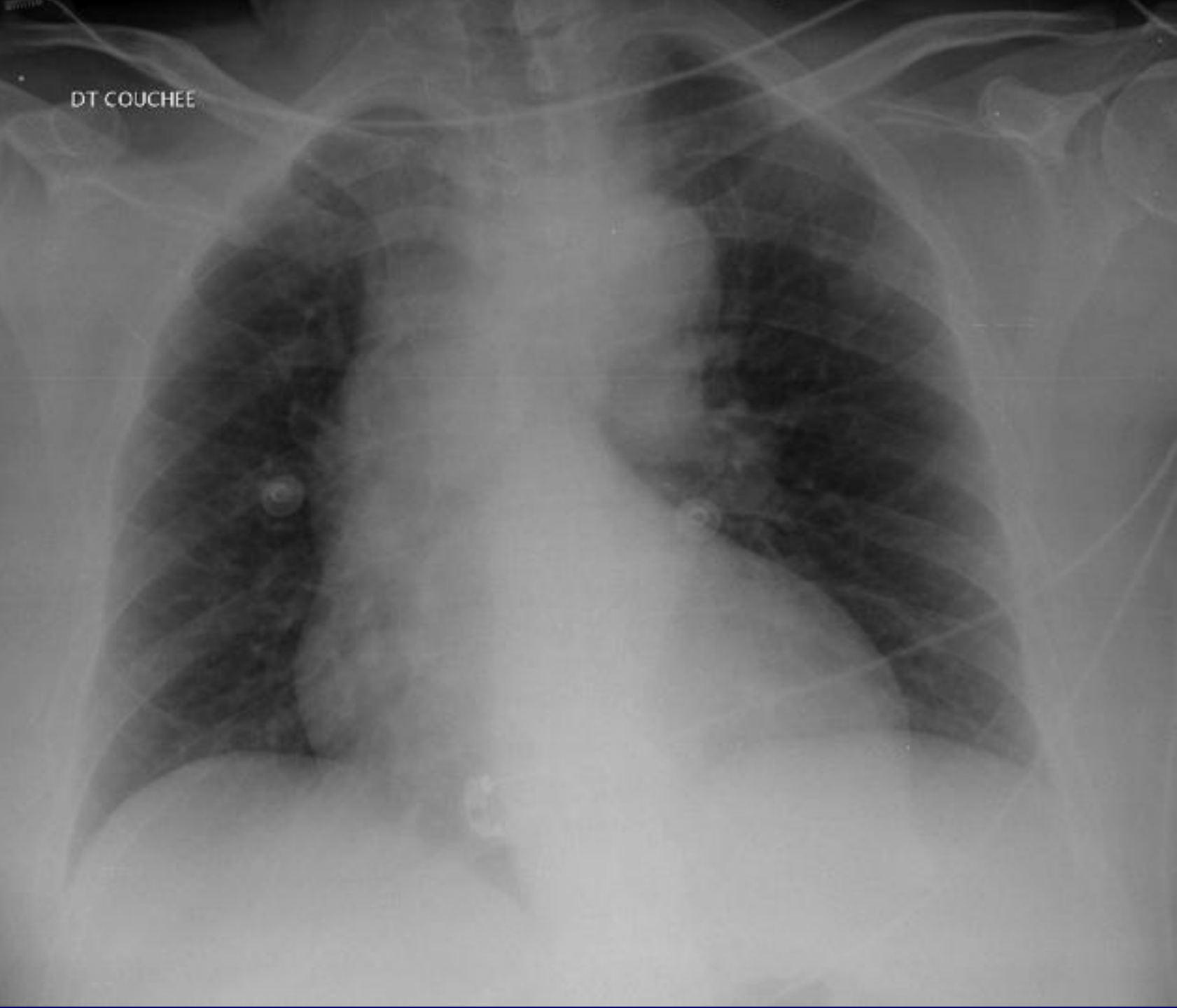

RT face et profil de meilleure qualité





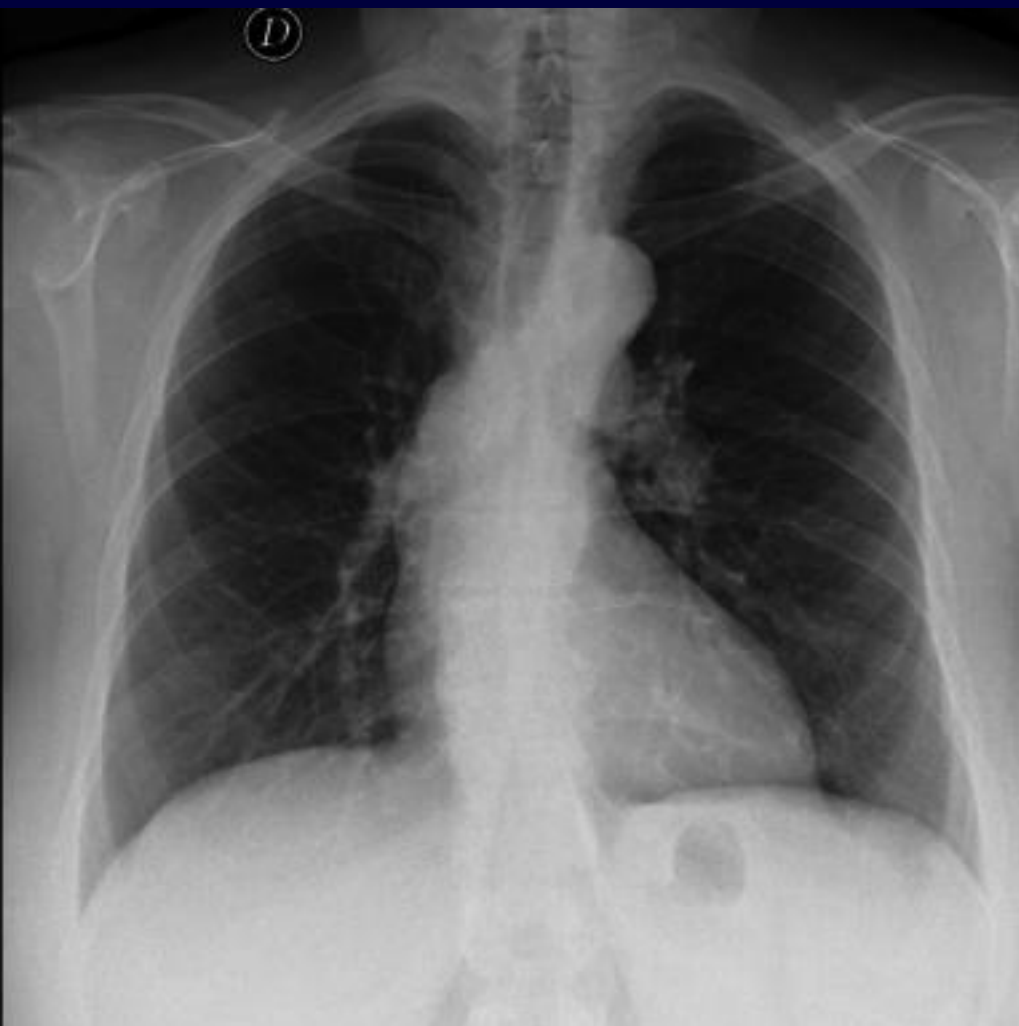

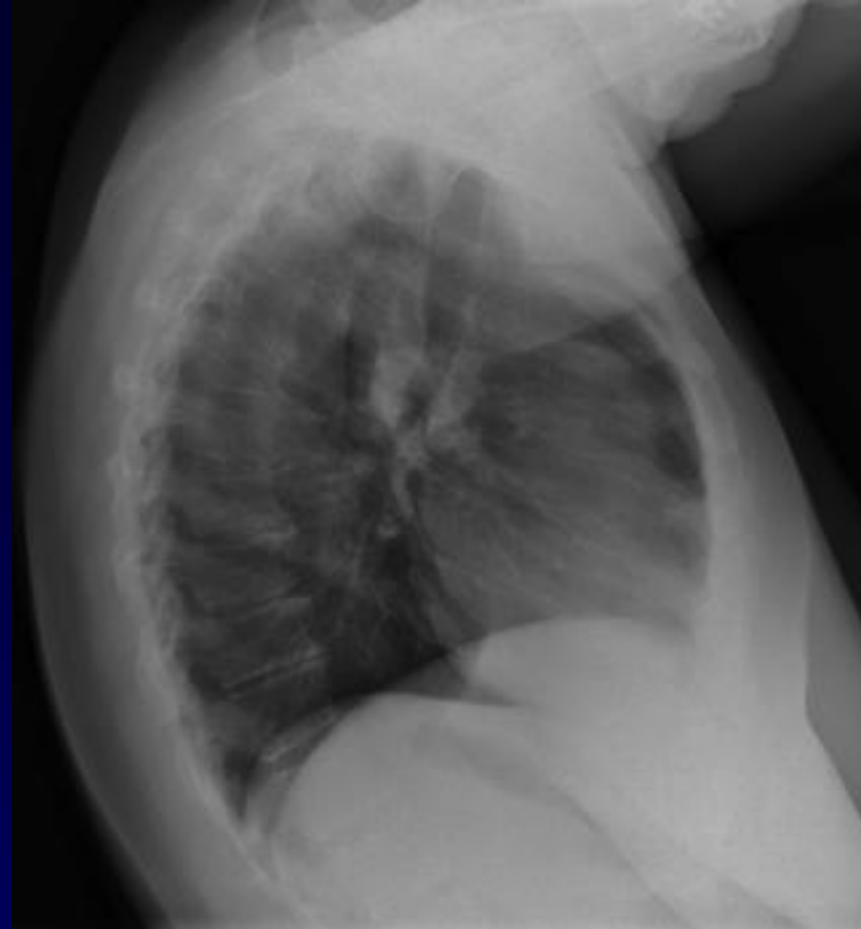

Diagnostic ?

# TDM thoracique non injecté (IRC)





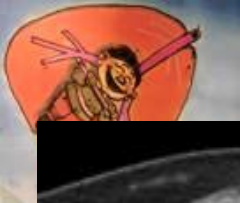

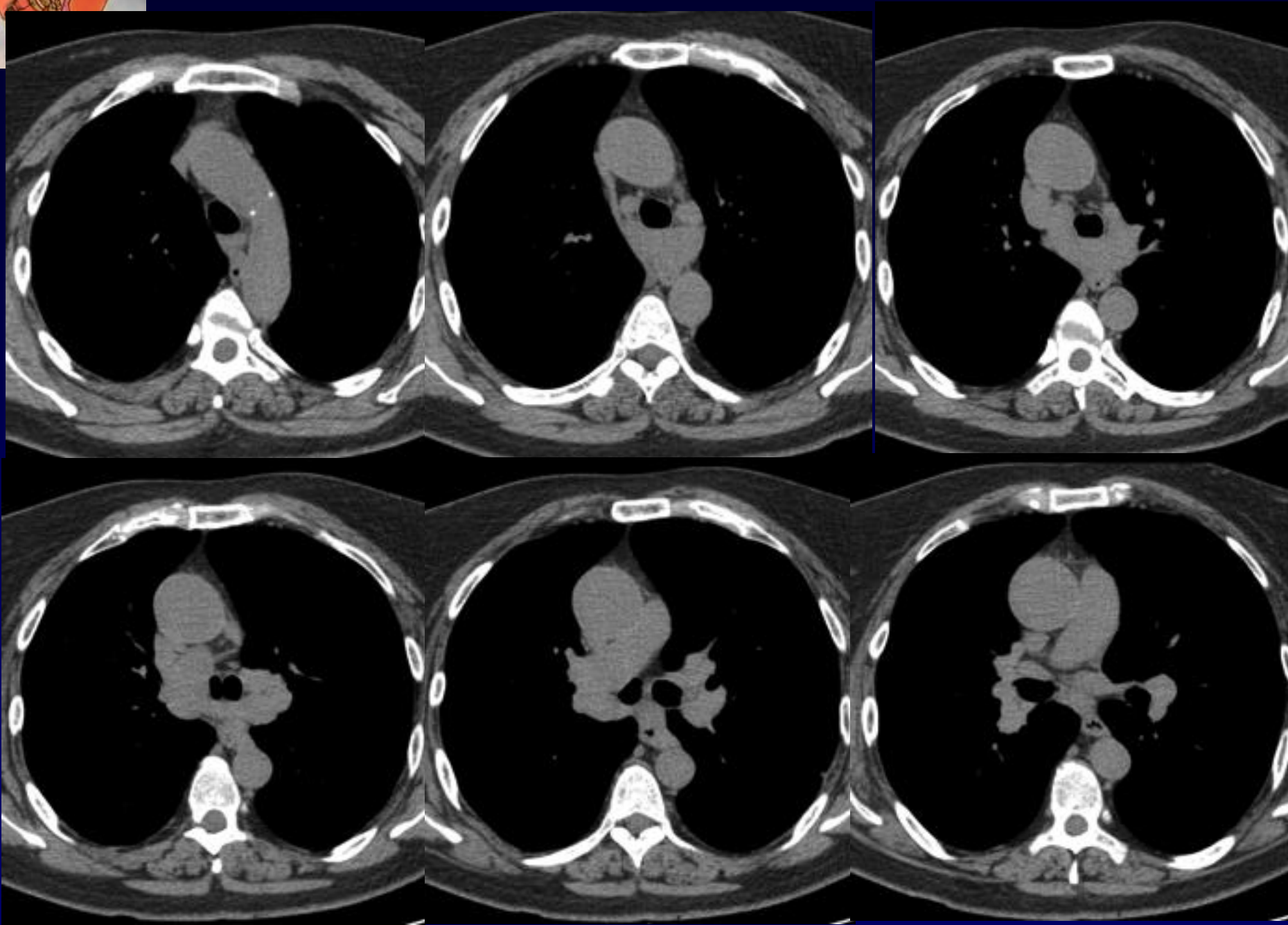

Diagnostic ?



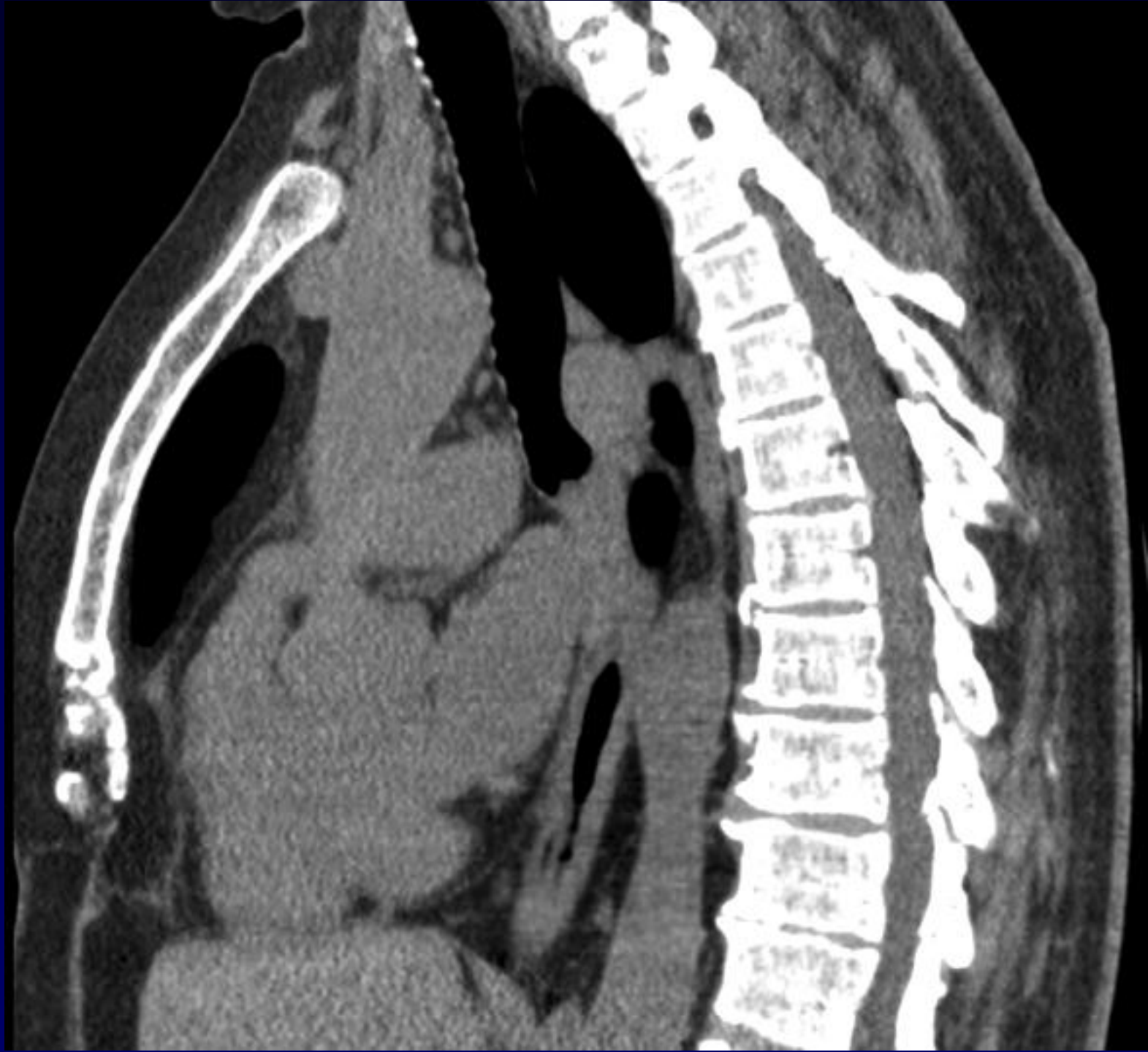

Diagnostic ?



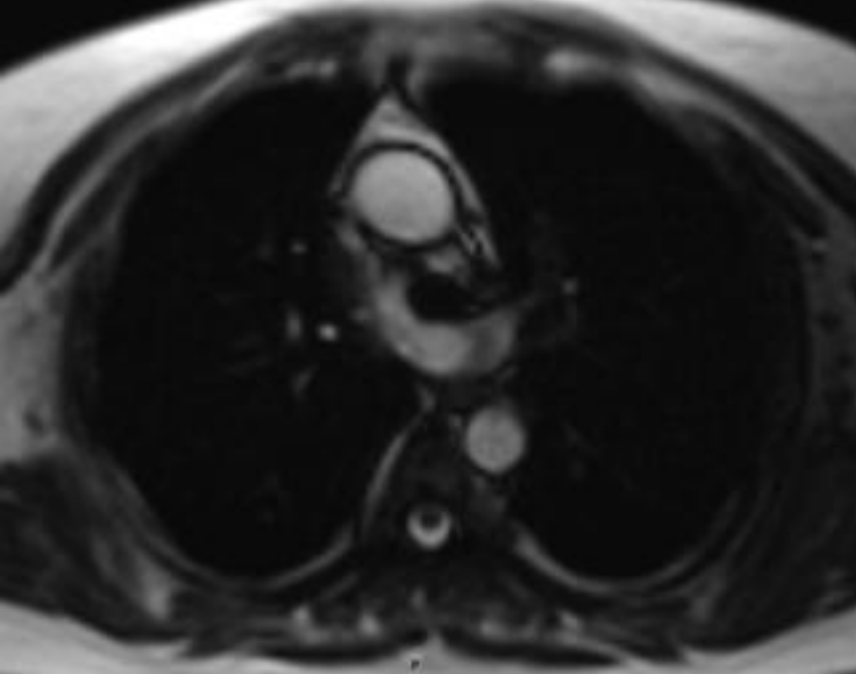

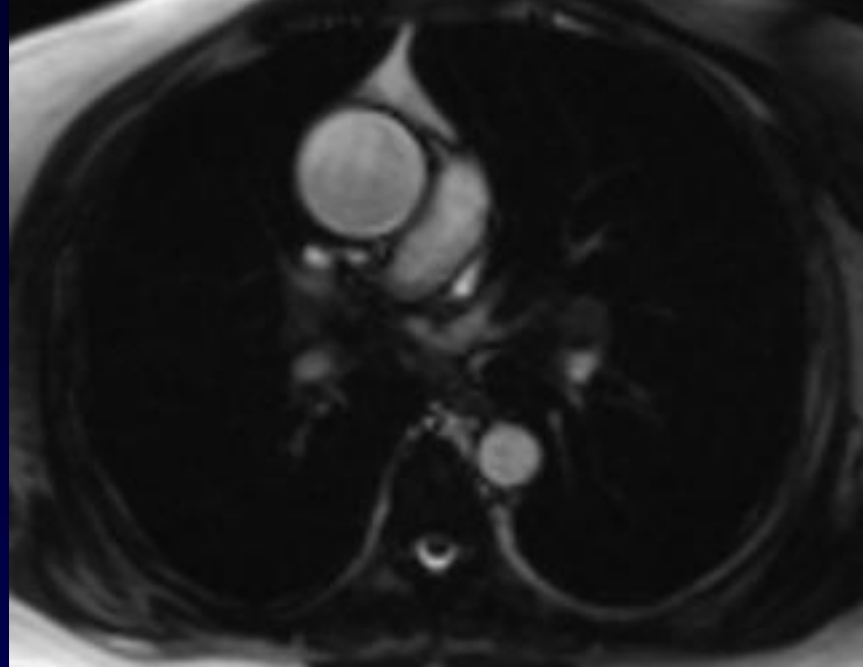

IRM thoracique non injecté (IRC)

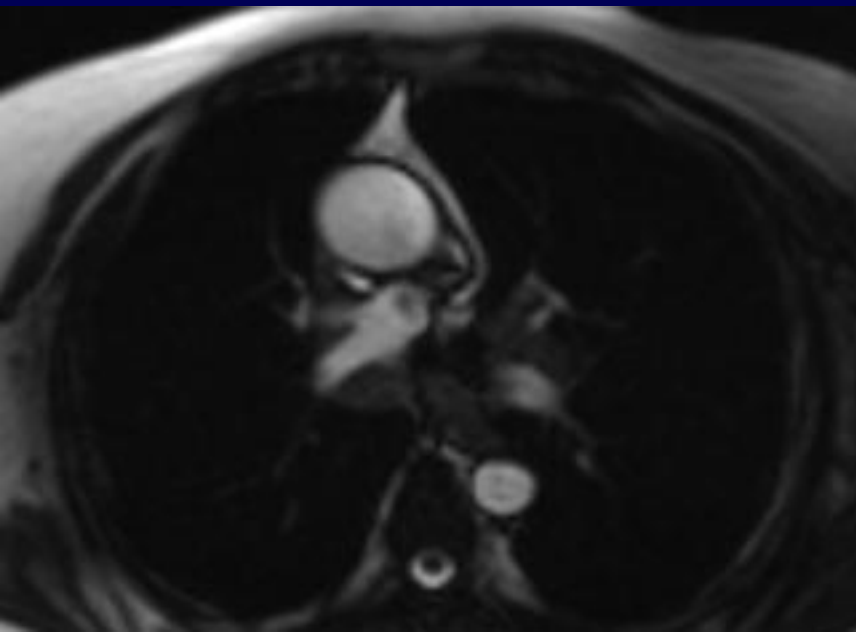

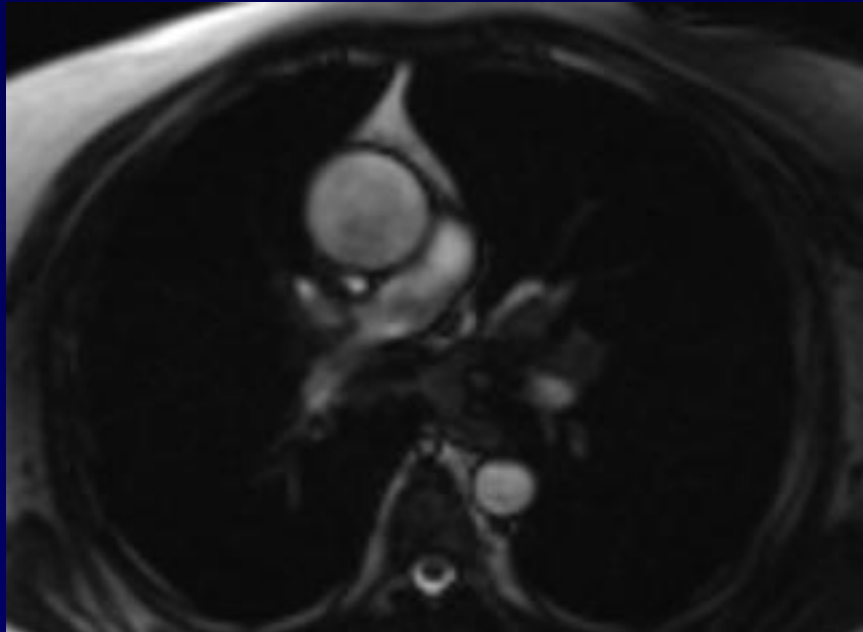

# IRM thoracique non injecté (IRC)









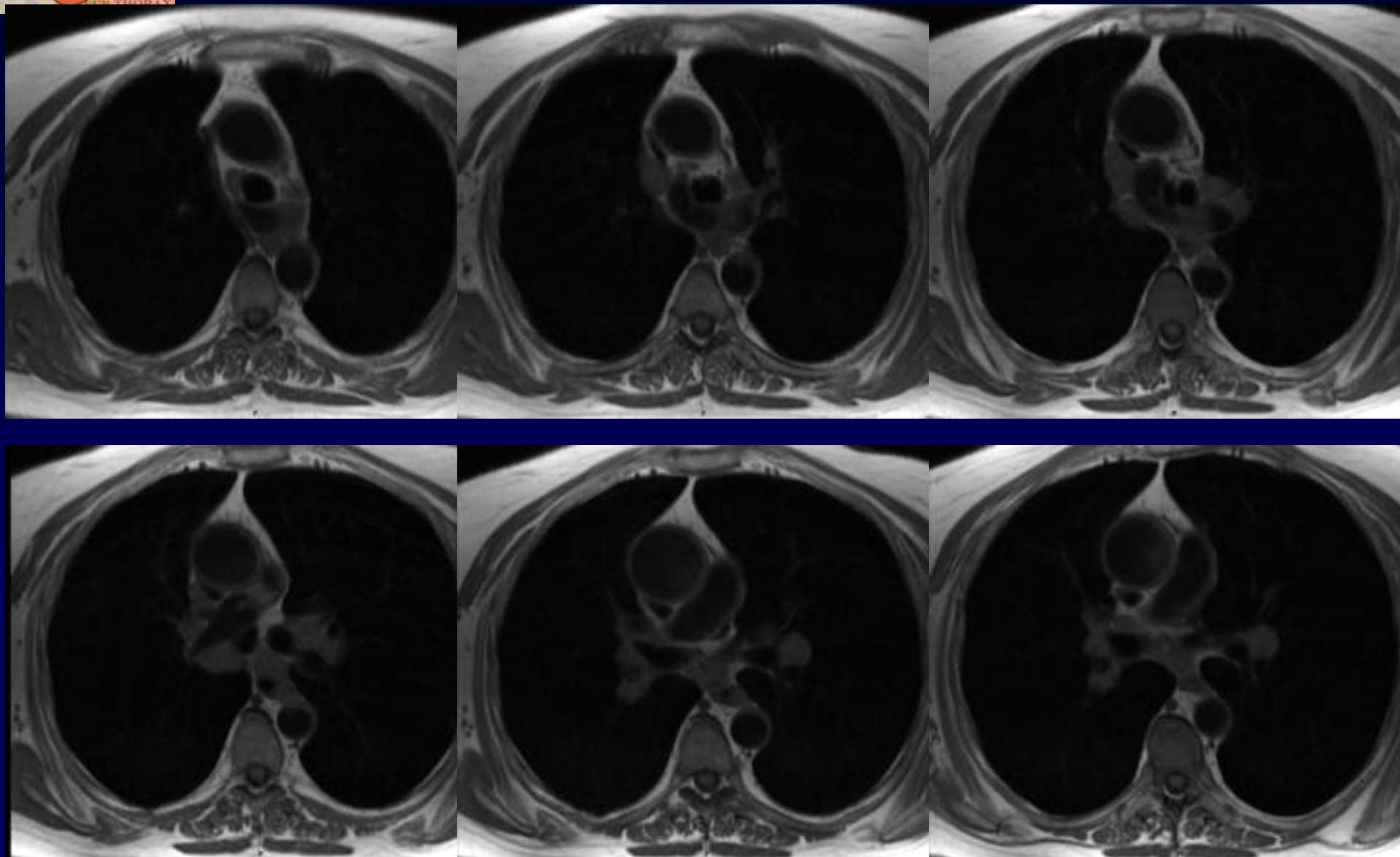



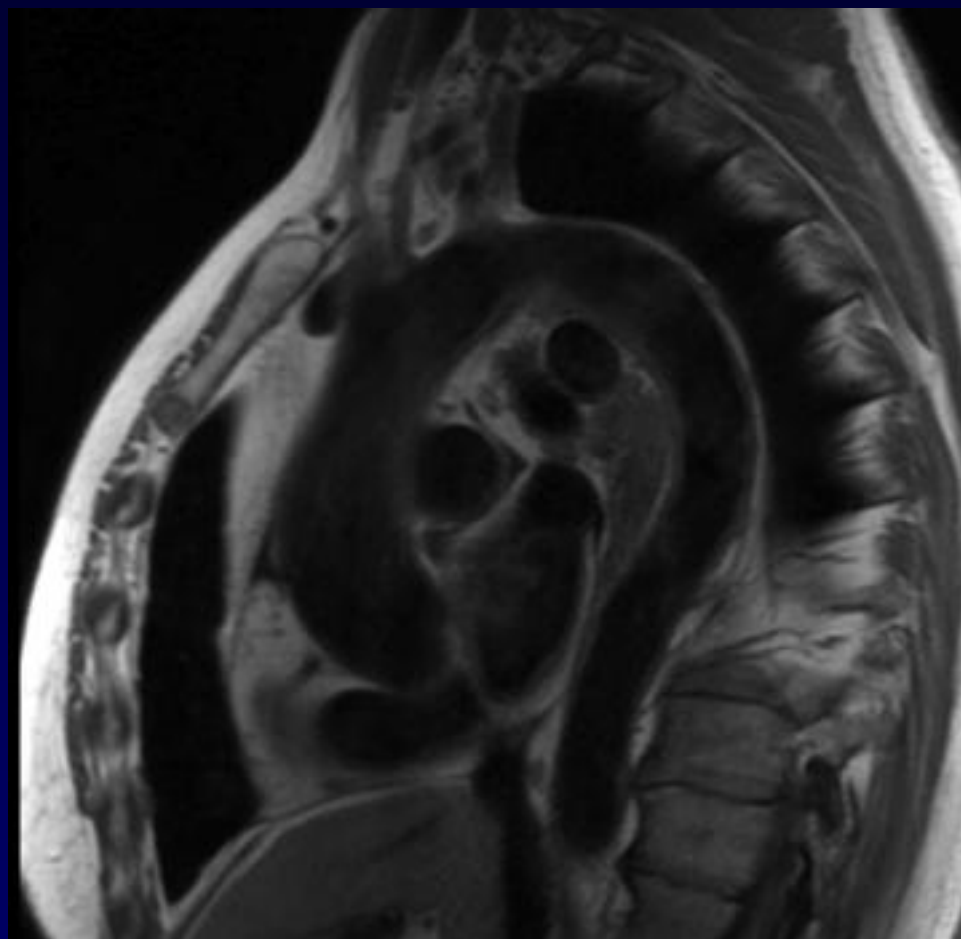

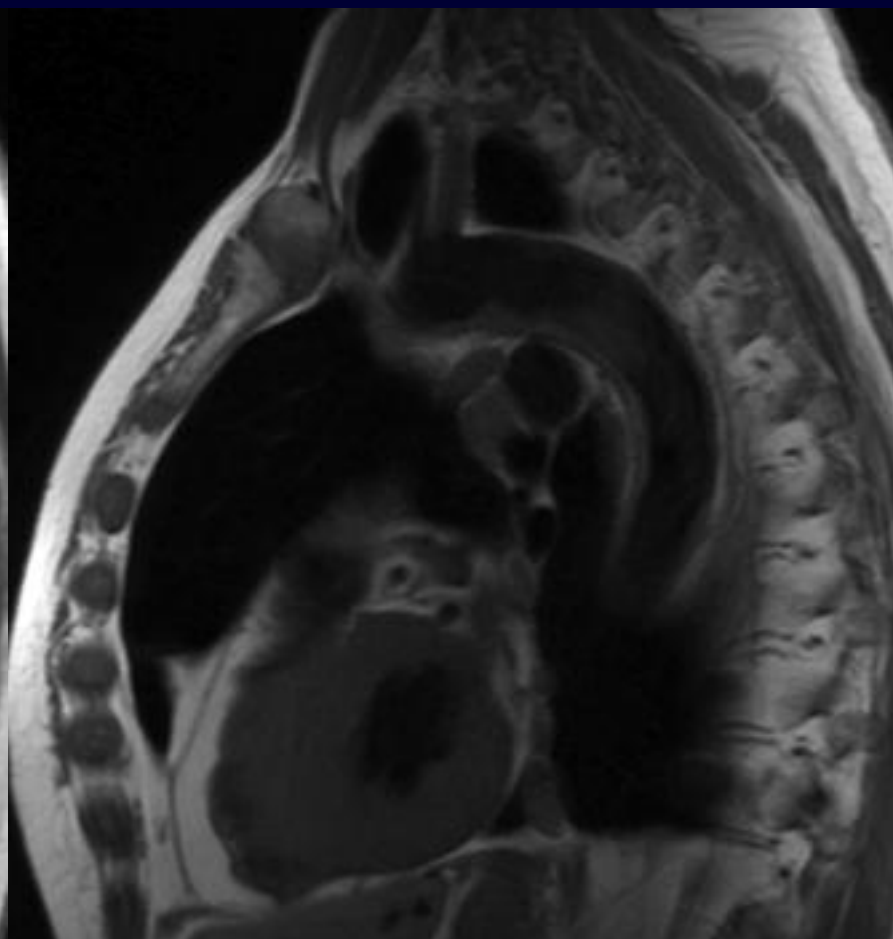

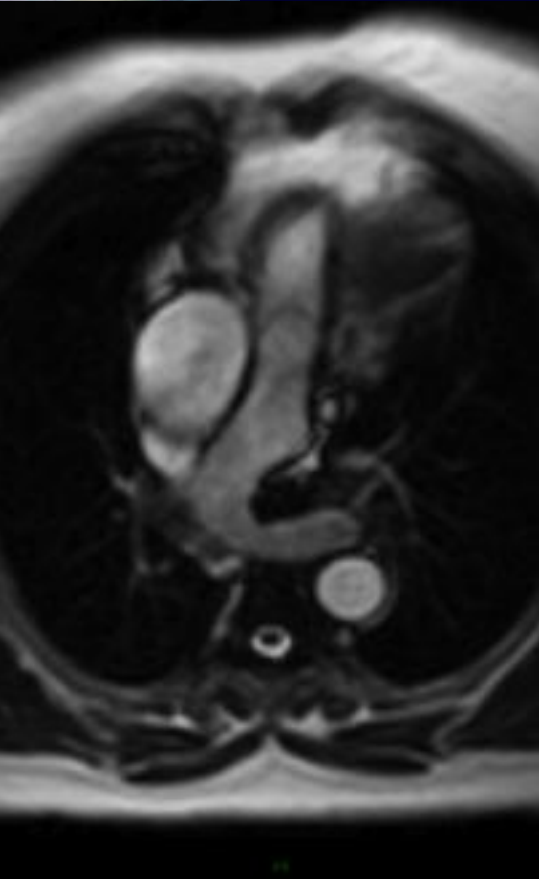

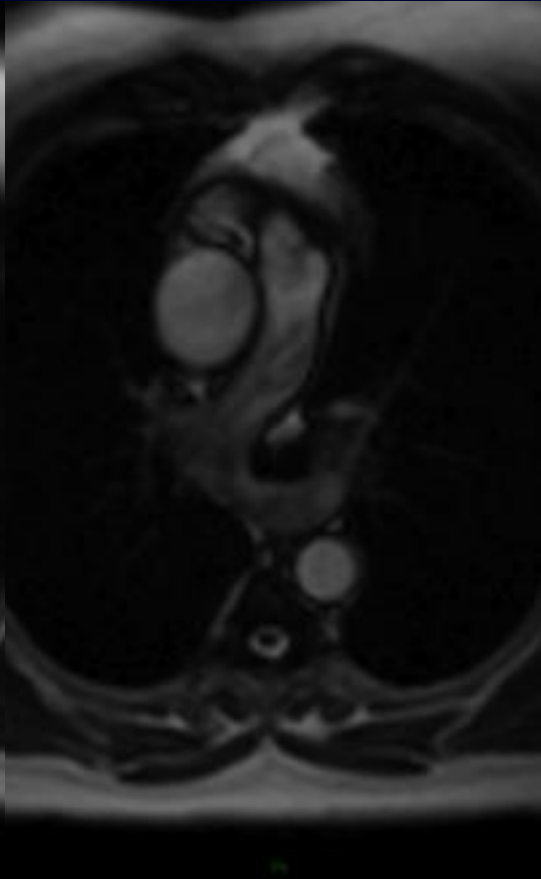

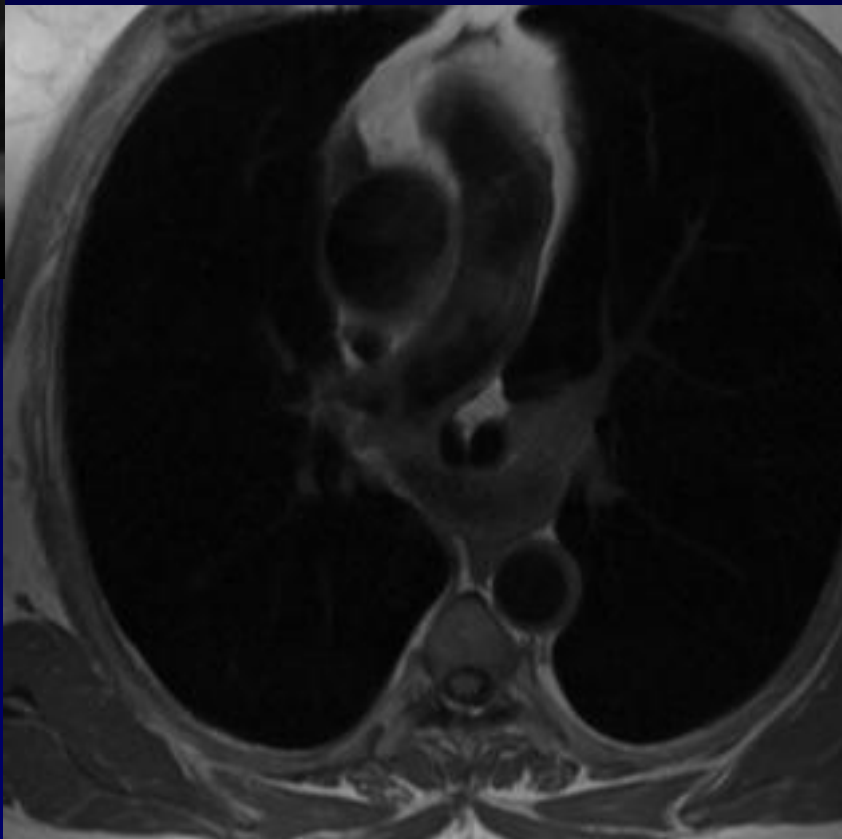

Diagnostic ?





# Artère pulmonaire gauche rétro-trachéale

Adénopathies médiastinales et hilaires bilatérales et  
symétrique (sarcoïdose stade I ?)